ORIGINAL ARTICLE

The Efficacy of Intra-Articular Methylprednisolone Injections in Treating Idiopathic Frozen Shoulder: Descriptive Case Series Study

ABDUL HAMEED¹, AMAN ULLAH KHAN KAKAR², KHUSHAL KHAN³, ATTIQ UR REHMAN⁴, IRFAN ADIL⁵, SALEEM KHAN⁶

²Associate Professor, Department of Orthopedic, Bolan Medical Complex Hospital Quetta, aaamankakar@yahoo.com

³Assistant Professor, Department of General Surgery PIMS, Islamabad, surgkhan@yahoo.com ⁴Associate professor. Department orthopedic Bolan Medical complex hospital Quetta.

*Associate professor. Department orthopedic Bolan Medical comp

⁵Department of Neurosurgery BMC/SPH, Quetta

⁶Assistant Professor, Department of Neurosurgery BMCH, Quetta

Correspondence to: Abdul Hameed, Email: hameed_surgeon@hotmail.com

ABSTRACTS

Introduction: Frozen shoulder is a clinical condition marked by painful limitations in both active and passive shoulder movements. There are several therapeutic options available aimed at restoring mobility and alleviating pain for individuals suffering from frozen shoulder. A significant indicator of this condition is the restriction of shoulder movement in all directions, affecting both passive and active ranges of motion.

Objective: To assess the effectiveness of intra-articular methylprednisolone injections in treating idiopathic frozen shoulder.

Methodology: This descriptive case series study was carried out in the Department of Orthopaedics at Bolan Medical College in Quetta. The study included patients aged between 30 and 60 years, of both genders, who were diagnosed with unilateral idiopathic (primary) frozen shoulder, specifically in phases I and II, and had experienced symptoms for less than six months. Participants were required to have a University of California Los Angeles (UCLA) shoulder rating scale score of 27 or lower. A 4cc injection was administered, consisting of 1cc of methylprednisolone (equivalent to 40mg) and 3cc of 2% lignocaine. The functional outcome was deemed acceptable according to the operational definition at the conclusion of the 12th week following the injection.

Results: The average age of the patients was 43.10 years, with a standard deviation of 9.66 years. A significant portion of the cohort, 59 patients (67.80%), was male, while 28 patients (32.20%) were female. The mean duration of symptoms reported was 3.58 months, with a standard deviation of 1.09 months. In most cases, 63 patients (72.40%) experienced symptoms for four months or less. A satisfactory functional outcome was noted in 52 patients, accounting for 59.80% of the total.

Conclusion: A satisfactory functional result from intra articular injection of methylprednisolone was noted in 52 patients, accounting for 59.80%, who were diagnosed with idiopathic frozen shoulder.

Keywords: idiopathic frozen shoulder, acceptable functional outcome, intra articular injection, methylprednisolone

INTRODUCTION

Frozen shoulder is a medical condition marked by painful limitations in both active and passive range of motion.¹

Frozen shoulder has typically been classified into two categories: primary (idiopathic) and secondary. The secondary type arises from pre-existing conditions, which may include diabetes mellitus, rotator cuff tendinopathy or tears, subacromial bursitis, biceps tendinopathy, recent shoulder surgery or trauma, as well as inflammatory diseases.^{2,3,4}

The incidence of frozen shoulder is approximately 3 percent in the general population.^{5,6} Frozen shoulder is typically characterized as having three overlapping phases.⁷(1) In which there is progressive stiffening and loss of motion in the shoulder with increasing pain on movement, usually referred to as 'painful' phase. (2) In which there is a gradual decrease in pain but stiffness remains and there is considerable restriction in the range of movement, usually referred to as the stiffening or 'freezing' phase. (3) In which there is an improvement in range of movement, usually referred to as the resolution phase.

This includes rest, non-steroidalanti-inflammatory drugs, active and passive mobilization, physiotherapy, oral and intraarticular corticosteroids, hydro-dilatation, manipulation under anesthesia, arthroscopic capsular release and suprascapular nerve block.^{8,9,10}

Diagnosis, in both primary and secondary settings, is based on clinical examination and medical history. A key alerting feature is restriction of shoulder movement in all directions— passive and active range of movement.¹¹

As per University of California Los Angeles (UCLA) shoulder rating scale at the end of 12th week, 15 (35. 7%) poor, 17 (40.5%). good and 10 (23.8%) patients with, frozen shoulder had excellent recovery (UCLA score of >27 was considered as good to excellent functional recovery).¹²

Received on 15-06-2023 Accepted on 25-09-2023 The rationale of this study was that data on this topic is scarce and reported outcome assessed on different scales, therefore the present study is designed to assess functional outcome of frozen shoulder on validated scale and if the study shows acceptable outcome then the same modality was subsequently used in similar cases.

MATERIALS AND METHODS

Study was started after seeking approval from 20st June 2021 to 21st May 2023 at the Department of Orthopaedics at Bolan Medical College in Quetta. Permission for data collections was duly sought from the Institutional Review Board of Bolan Medical College. Confidentiality of data of patients was maintained strictly. Patients were selected from OPD of ward BMC, once they fulfilled the inclusion criteria. All the data of the patient was collected and recorded in the Proforma after getting an informed and written consent. Patients will then be shifted to day care procedure room. Informed consent was obtained and patients were made as comfortable as possible. Sterile technique was utilized and gloves worn. A 4cc preparation (1cc methylprednisolone equal to 40mg and 3cc lignocaine 2%) was made. The affected shoulder is palpated until the distal, lateral and posterior edges of the acromion are identified and marked (e.g. thumbnail or marker). The skin should be cleaned with alcohol swabs or chlorhexidine and allowed to dry completely. Topical anesthesia such as lignoacaine (lidocaine) was applied to anaesthetize the shoulder 3-5 min was allowed to ensure that the area is sufficiently anaesthetized before injecting the preparation. A 22-gauge IV cannula, was inserted inferior to the posterolateral corner of the acromion, aiming the needle medially and slightly anteriorly under the acromion with the tip directed to the under surface of the acromion. The needle was then being advanced to the joint cavity. Prior to injection, the plunger withdraw, which may return synovial fluid and confirm the correct location. This was also ensured that a blood vessel has not been entered. The preparation was injected. An adhesive strip was used to cover the injection site after the

¹Assistant Professor Department of Orthopedic, Bolan Medical Complex Hospital Quetta, hameed_surgeon@hotmail.com

procedure. The procedure was performed by surgeon having more than 2 years of orthopaedic experience. After the procedure, patients was advised to limit activity for 24 hours and counselled to use ice and analgesia. Patients were taught to start active home exercises after 24 hours. OPD follow ups were carried out at 3rd, 6th, 9th and 12th week of injection. Functional outcome was labelled as acceptable as per operational definition at the end of 12th week of injection.

Data Analysis: The data was entered and analyzed into statistical package for social sciences (SPSS version 11). Frequency and percentage was computed for categorical variable such as gender, and functional outcome. Mean and standard deviation was computed for age, duration of the symptoms and university of California Los Angeles scores. Effect modifier was controlled by stratification of age, gender and duration of symptoms through chi square test. P value ≤ 0.05 was taken as significant.

RESULTS

Mean age of the patients was 34.09 ± 7.33 years. (Table 1), There were 114 (65.50%) patients with <45 years of age. (Figure 1), Majority 118 (67.80%) patients were males and 56 (32.20%) were females. (Figure 2), Mean duration of symptoms was 2.34 \pm 1.09months. (Table 2)

In majority of the patients 126 (72.40%), duration of symptoms was \leq 4 months. (Figure 3)

Mean UCLA score was 15.90 ±2.89. (Table 3)

Acceptable functional outcome was observed in 104 (59.80%) patients. (Figure 4)

Cross-tabulation was done to see the effect of age, gender and duration of symptoms on the outcome. Chi-square test was applied. Results are shown in table 4-6.

	Tab	le	1:	Age	of	the	patients
--	-----	----	----	-----	----	-----	----------

Mean ±SD	Minimum	Maximum
34.09 ±7.33	31	60

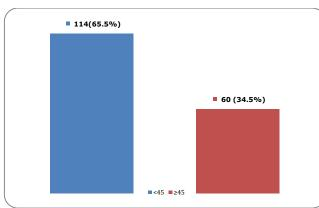

Figure 1: Age groups

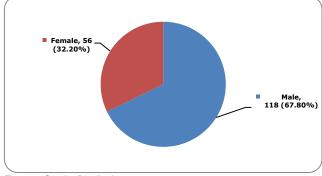

Figure 2: Gender Distribution

Table 2: Duration of symptoms (in months)

Mean ±SD	Minimum	Maximum
2.34 ±1.09	2	5

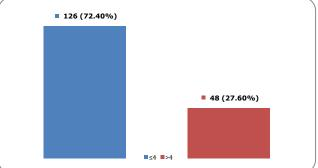

Figure 3: Duration of Symptoms (in months)

Table 3: University of California Los Angeles Scores				
Mean ±SD	Minimum	Maximum		
15.90 ±2.89	23	33		

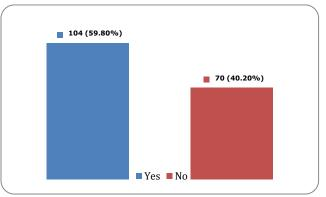

Figure 4: Acceptable Functional Outcome

Table 4:	Compariso	n of age	with	Functional	Outcome	

	Functional Outcome		Total	p-value*
Age (in years)	Yes	No	rotai	p-value
<45	72 (69.2)	26 (60)	114(65.5)	
≥45	32 (30.8)	28 (40)	60 (34.5)	0.242
Total	104 (100)	70 (100)	174 (100)	

N(%),*chi-square test applied taking p-value ≤0.05 significant

Table 5: Comparison of gender with Functional Outcome n=87

Gender	Functional O	Functional Outcome		p-value*
Gender	Yes	No	Total	p-value
Male	70 (67.3)	28 (68.6)	98 (67.8)	
Female	34 (32.7)	26 (31.4)	60(32.2)	0.701
Total	104 (100)	54(100)	158(100)	
n(%) *chi-square test applied taking p-value <0.05 significant				

n(%),*chi-square test applied taking p-value ≤0.05 significant

Table 6: Comparise	on of duration of symptoms with Functional Outcome) of duration of symptoms with	
Duration of	Functional Outcome	Functional Outcome	

Duration of	Functional Outcome			
symptoms (in months)	Yes	No	Total	p-value*
≤4	80 (76.9)	46 (65.7)	126 (72.4)	
>4	24 (23.1)	24 (34.3)	48 (27.6)	0.130
Total	104 (100)	70 (100)	174 (100)	

n(%),*chi-square test applied taking p-value ≤0.05 significant

DISCUSSION

Numerous approaches exist for the treatment of frozen shoulder, each reporting varying degrees of success. Symptoms associated with frozen shoulder tend to improve significantly when deep heating is used in conjunction with stretching exercises. In contrast, superficial heating alone has proven to be less effective.¹⁶

Traditionally stretching exercises have been used to stretch the shoulder capsule. Continuous passive motion has shown more promising results as compared to this traditional practice.¹⁷

The combination of oral steroids, non-steroidal antiinflammatory drugs, and physiotherapy offers effective pain relief, typically lasting no longer than six weeks.¹¹ In this study, a satisfactory functional outcome was noted in 52 patients, representing 59.80%. According to the University of California Los Angeles (UCLA) shoulder rating scale at the conclusion of the 12th week, 15 patients (35.7%) were classified as poor, 17 patients (40.5%) as good, and 10 patients (23.8%) with frozen shoulder achieved excellent recovery, with a UCLA score exceeding 27 indicating good to excellent functional recovery.¹²

Dudkiewicz I et al. (2004) conducted a study involving 54 patients, with an average follow-up period of 9.2 years, and concluded that conservative primary treatment for frozen shoulder, specifically physiotherapy and intra-articular steroid injections, proved to be an effective long-term treatment approach.^{19,20} In the research by Dierks and Stevens, seventy-seven patients with idiopathic frozen shoulder were evaluated to compare the outcomes of exercising within pain limits versus undergoing intensive physical therapy. The findings indicated that patients who engaged in exercise within their pain thresholds experienced better results than those who received intensive physical therapy.²¹

Farrell CM et al, reported that, in patients with persistent severe stiffness, manipulation of shoulder under general anaesthesia improves range of movement at shoulder joint for a mean period of 15 years after treatment.²² Some authors have claimed that this does not add to the benefit of exercise program.²¹

It included 27 patients of frozen shoulder (Adhesive Capsulitis) using guidelines issued by the Dutch College of General Practitioners.^{22,23}

Frozen shoulder predominantly affects women in their 50s, often impacting the non-dominant arm, and can present bilaterally in up to 34% of cases.²⁴

The incidence is even greater among individuals with insulindependent diabetes, reaching 36%, and there is a higher likelihood of bilateral shoulder involvement.²⁵

A randomized, placebo-controlled trial assessed the efficacy of physiotherapy alone versus a single intra-articular steroid injection administered under X-ray guidance. The findings indicated that while supervised physiotherapy alone offers limited benefits, combining it with a steroid injection significantly alleviates both pain and disability.^{26,27}

Research by Van der Wind demonstrated that steroid injections administered by a general practitioner were more effective than physiotherapy alone after six weeks.²⁸

A meta-analysis examining the efficacy of intra-articular steroids revealed that treatment success is influenced by the duration of symptoms, indicating that patients who receive injections earlier in their condition tend to experience faster recovery.²⁹

In a similar vein, another study demonstrated that administering corticosteroid injections during the initial stages of adhesive capsulitis enables patients to regain mobility before the onset of severe fibrosis.³⁰

Rizk conducted a study comparing four different treatment approaches: intra-articular methylprednisolone combined with lidocaine, intra-articular lidocaine alone, intrabursal methylprednisolone with lidocaine, and intrabursal lidocaine. The findings indicated no significant difference in pain scores or shoulder mobility at 24 weeks between the intra-articular methylprednisolone plus lidocaine and lidocaine alone.³¹

There is ongoing discussion regarding the effectiveness of single versus multiple injections. Evidence suggests that up to three injections can be beneficial, while the advantages of four to six injections remain limited.³²

De Jong et al. noted that the effectiveness of steroid injections is dependent on the dosage administered. In a specific case,³³ six patients (22.2%) required a second injection, as frozen shoulder in diabetic individuals tends to be more severe and resistant to treatment.34A study conducted in South Korea concluded that enhanced targeting of the intra-articular space ultrasound guidance through can yield improved outcomes.³⁵Compared to traditional palpation-guided techniques, ultrasound guidance resulted in a 43.0% reduction in procedural pain (p < 0.001), a 58.5% decrease in absolute pain scores at the two-week mark, and a 75% reduction in VAS pain scores.³⁶

Most patients with primary frozen shoulder have no history of shoulder trauma. They usually give a history of insidious onset of pain, followed by a loss of motion. Night and rest pain are common in the early stages. Patients who suffer from secondary frozen shoulder often give a history of known diabetes mellitus.³⁷

The prevalence of frozen shoulder among diabetic patients is reported to range from 10% to 36%. Additionally, several other conditions have been linked to frozen shoulder, which may assist in the diagnostic process. These include hyperthyroidism, hypothyroidism, hypoadrenalism, Parkinson's disease, cardiovascular disease, and a prior history of stroke.³⁸

A history of recent surgical procedures, including cardiac surgery, neurosurgery, and radical neck dissection, has been linked to the onset of secondary frozen shoulder. In the initial stages of this condition, the primary symptom is pain that occurs at the limits of shoulder movement. Patients in stages 1 and 2 typically report tenderness upon palpation of both the anterior and posterior shoulder capsules, along with pain that radiates to the deltoid insertion. As the condition progresses, mild disuse atrophy may be observed in the deltoid and supraspinatus muscles. Additionally, there may be widespread tenderness upon palpation of the glenohumeral joint, which can also extend to the trapezius and interscapular regions.³⁹

The spread of this tenderness into the neck and upper back is attributed to the protective splinting of the affected shoulder. A complete loss of external rotation is recognized as a characteristic sign of frozen shoulder.⁴⁰

It is crucial to determine whether this loss of external rotation is present in both active and passive movements. If passive external rotation is intact while active external rotation is absent, the possibility of a rotator cuff tear should be investigated. In cases of severely affected frozen shoulder, most movement is observed at the scapulothoracic joint, with extension and horizontal adduction being the least impacted by the disease process.⁴¹

The literature indicates that intra-articular injections provide superior pain relief compared to physiotherapy, analgesics, or placebo treatments. A review from the Cochrane database also suggests that while these injections may offer short-term benefits, the effects are often modest and may not be sustained over time. However, their efficacy is enhanced when combined with other treatment modalities, as demonstrated by the research conducted by Carrette et al.^{42,43,44}

Research demonstrated that the combination of intraarticular steroids and physiotherapy significantly enhanced shoulder range of motion compared to the use of either treatment alone. More recent findings indicate that a combination of triamcinolone steroids and a distension of 21 ml per injection yielded comparable results to manipulation under anaesthesia after two years. This implies that the outpatient procedure they proposed can achieve similar outcomes while minimizing the risks associated with anaesthesia-related manipulation.

CONCLUSION

A satisfactory functional result from intra-articular injection of methylprednisolone was noted in 104 patients, accounting for 59.80%, who were diagnosed with idiopathic frozen shoulder.

REFERENCES

- Richards DP, Glogau AI, Schwarts M, Harn J. Relation between adhesive capsulitis and acromial morphology. Arthroscopy. 2004;20:614-9.
- McLaughlin HL. On the frozen shoulder. Bull Hosp Joint Dis. 1951;12(2):383-93.
- Lundberg BJ. The frozen shoulder. Clinical and radio graphical observations. The effect of manipulation under general anesthesia. Structure and glycosaminoglycan content of the joint capsule. Local bone metabolism. Acta Orthop Scand Suppl. 1969;119:1-59.
- Binder AI, Bulgen DY, Hazleman BL, Tudor J, Wraight P. Frozen shoulder: an arthrographic and radionuclear scan assessment. Ann Rheum Dis. 1984;43(3):365,69.
- Tighe CB, Oakley WS Jr. The prevalence of a diabetic condition and adhesive capsulitis of the shoulder. South Med J. 2008;101,(6):591-95.
- Bridgman JF. Periarthritis of the shoulder and diabetes mellitus. Ann Rheum Dis. 1972; 31(1):69-71.
- 7. Dias R, Cutts S, Massoud S. Frozen shoulder. BMJ. 2005;331:1453-6.
- Favejee MM, Huisstede BM, Koes BW. Frozen shoulder: the effectiveness of conservative and surgical interventions systematic review. Br J Sports Med. 2011;45;49-56.
- Saqlain HA, Zubari A, Taufiq I. Functional outcome of frozen shoulder after manipulation under anesthesia. J Pak Med Assoc. 2007;57:181-5.
- Lorbach 0, Anagnostakos K, Scherf C, SeilR, Kohn D, r Pape D. Nonoperative management of adhesive capsulitis of the shoulder: oral cortisone application versus intra-articular cortisone injections. J Shoulder Elbow Surg. 2010;19:472-9.
- Ahinad I, Askar Z, Durrani Z, Idrees M, Ayaz M, Hakim A. Intraarticular injection of methylprednisolone for idiopathic frozen shoulder. Pak J Med Sci 2009;17:16-8.
- Bal A, Eksioglu E, Gulec B, Aydog E, Gurcay E, Cakci A. Effectiveness of corticosteroid injection in adhesive capsulitis. Clin Rehabil. 2008;22:503-12.
- Buchbinder R, Green S, Forbes A, Hall S, Lawler G. Arthrographic joint distension with saline and steroid improves function and reduces pain in patients with painful stiff shoulder; results of a randomized, double blind, placebo controlled trial. Ann Rheum Dis. 2004;63:302-9.
- Ozkan K, ozcekic N, sarar S, Cefit H, Ozkan FU, Unay K. Suprascapular nerve block for treatment of frozen shoulder. Saudi J Aanaesth 2012;6:52-5.
- New Zealand guidelines group. The diagnosis and management of soft tissue shoulder injuries and related disorders. Wellington: new Zealand guidelines group;2004.
- Leung MŠ, Cheing GL. Effects of deep and superficial heating in the management of frozen shoulder. J Rehabil Med 2008; 40:145-50.
- Buchbinder R, Green S, Youd JM, Johnston RV. Oral steroids for adhesive capsulitis. Cochrane Database Syst Rev 2006 Oct 18: CD006189
- Widiastuti-Samekto M, Sianturi GP. Frozen shoulder syndrome: comparison of oral route corticosteroid and intra-articular corticosteroid injection. Med J Malaysia 2004; 59:312-6.
- Diercks RL, Stevens M. Gentle thawing of the frozen shoulder: a prospective study of supervised neglect versus intensive Physical therapy in seventy seven patients with frozen shoulder syndrome followed up for two years. J Shoulder Elbow Surg 2004; 13:499-502.
- Kivimäki J, Pohjolainen T, Malmivaara A, et al. Manipulation under anaesthesia with home exercises versus home exercises alone in the treatment of frozen shoulder: a randomized, controlled trial with 125 patients. J Shoulder Elbow Surg 2007; 16:722-6.)
- Van der Windt DA, Koes BW, de Jong BA, Bouter LM. Shoulder disorders in general practice; incidence, patient characteristics and management. Ann Rheum Dis 1995;54:959-64.

- Bakker Jf, deJongh L, Jonquiere M, Mens J, Oosterhuis WW, Poppelaars A, et al. Standaard Schouder K lachten[Practice guidelines for shoulder complaints] Huisarts Wet 1990;33:196-202.
- Placzek JD, Roubal PJ, Freeman DC, Xulig K, Nasser S, Pagett BT. Long term effectiveness of translational manipulation for adhesive capsulitis. Clin Ortho 1998;356:181-91.
- Chambler AFW, Carr AJ. Aspects of current management: the role of surgery in frozen shoulder. J Bone Joint Surg 2003;85:789-95.
- Harrast M, Rao A. The stiff shoulder. Phys Med Rehabil Clin North Am 2004;15:557-573.
- 26. Hannafin JA, Chiaia TA. Adhesive capsulitis: a treatment approach. Clin Orthop 2000;372:95-109.
- 27. Neviaser JS. Adhesive capsulitis of the shoulder. J Bone Joint Surg 1945;27:211-22.
- 28. Simmonds FA. Shoulder pain: with particular reference to the 'frozen shoulder. Bone Joint Surg [Br] 1949;31-B:426-32.
- Lundberg Bi. The frozen shoulder. Acta Orthop Scand 1969;119:1-59.
 Tighe CB, Oakley WS Jr. The prevalence of a diabetic condition and
- adhesive capsulitis of the shoulder. South Med J 2008;101:591-5.
 31. Dudkiewicz I, Oran A, Salai M, Palti R and Pritsch M. Idiopathic adhesive capsulitis:long term results on conservative treatment. Isr Med Assoc J 2004;6:524-6.
- 32. Sheridan MA, Hannafin JA. Upper extremity:emphasis on frozen shoulder.Ortho Clin North Am 2006;37:531-9.
- Marx RG, Malizia RW, Kenter K, Wickiewicz TL, Hannafin JA. Intraarticular Corticosteroid Injection for the Treatment of Idiopathic Adhesive Capsulitis of the Shoulder. HSS J 2007;3:202-7.
- Griggs SM, Ahn A, Green A. Idiopathic adhesive capsulitis. A prospective functional outcome study of nonoperative treatment. J Bone Joint Surg Am 2000;82-A(10):1398-407.
- Carette S, Moffet H, Tardif J, Bessette L, Morin L, Fremont P, et al. Intraarticular corticosteroids, supervised physiotherapy, or a combination of the two in the treatment of adhesive capsulitis of the shoulder: a placebo-controlled trial. Arthritis Rheum 2003;48:829-838.
- Van der Windt DA, Koes BW, Deville W, Boeke AJP, de Jong BA, Bouter LM. Effectiveness of corticosteroid injections versus physiotherapy for treatment of painful stiff shoulder in primary care: randomised trial. BMJ 1998;317:1292-6.
- 37. Hazelman BD. The painful stiff shoulder. Rheumatol Phys Med1972;11:413- 21.
- Rizk T, Pinals R, Talaiver A. Corticosteroid injections in adhesive capsulitis: investigation of their value and site. Arch Phys Med 1991;72:20-22.
- Shah N, Lewis M. Shoulder adhesive capsulitis: systematic review of randomized trials using multiple corticosteroid injections. Br J Gen Pract 2007;57:662-7.
- De Jong BA, Dahmen R, Hogeweg JA, Marti RK. Intra-articular triamcinolone acetonide injection in patients with capsulitis of the shoulder: A comparative study of two dose regimes. Clin Rehab1998;12:211-5.
- Griggs SM, Ahn A, Green A. Idiopathic adhesive capsulitis. A prospective functional outcome study of nonoperative treatment. J Bone Joint Surg Am2000;82A:1398-407.
- Lee HJ, Lim KB, Kim DY, Lee KT. Randomized controlled trial for efficacy of intarticular injection for adhesive capsulitis: ultrasonography-guided versus blind technique. Arch Phys Med Rehab 2009;90:1997-2002.
- Sibbitt WL, Peisajovich A, Michael AA. Does sonographic needle guidance affect the clinical outcome of intraarticular injections? J Rheumatol 2009;36:1892-902.
- Richards DP, Glogau AI, Schwarts M, Harn J. Relation between adhesive capsulitis and acromial morphology. Arthroscopy 2004;20:614-9.

This article may be cited as: Hameed A, Kakar AUK, Khan K, Rehman AU, Adil I, Khan S: The Efficacy of Intra-Articular Methylprednisolone Injections in Treating Idiopathic Frozen Shoulder: Descriptive Case Series Study. Pak J Med Health Sci, 2023; 17(10): 142-145.